Periodontal Surgery Incisions

Bevel incision



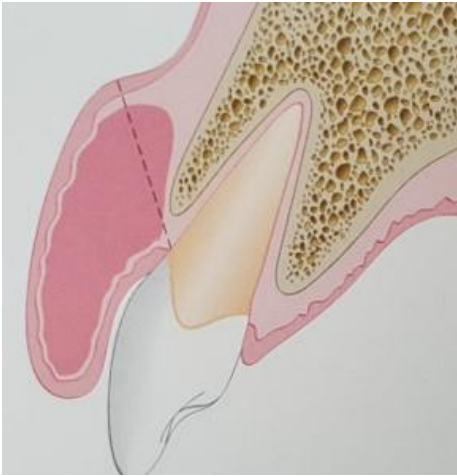

Internal or reverse bevel – insufficient AG



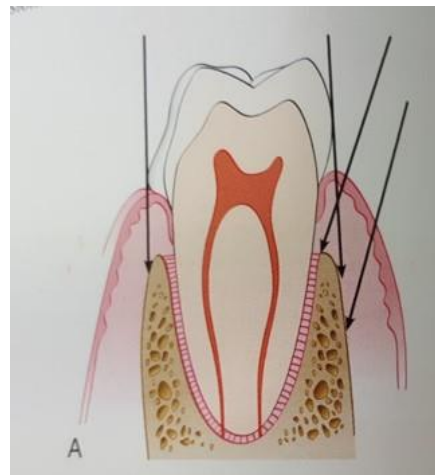

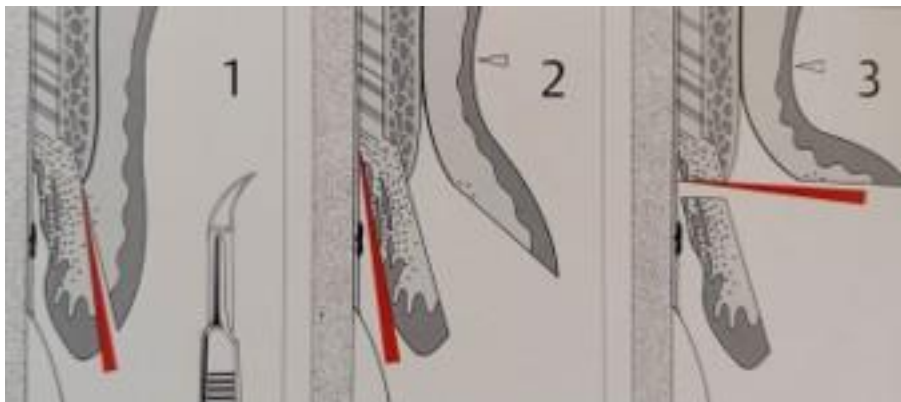

First incision – internal bevel



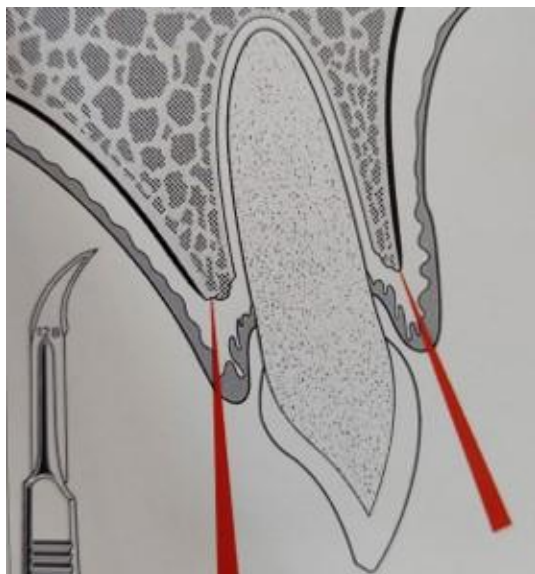

Second incision – sulcular



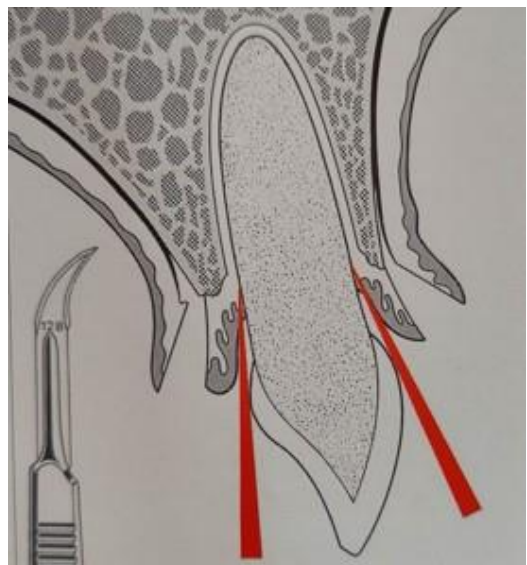

Third incision – vertical incision to remove wedge (see above)